

This brand-new eLearning course is designed for all MSK healthcare professionals who (wish to) examine the shoulder joint with MSK ultrasound. Upon successful completion of this course, you will be awarded 20 European CME credits (ECMECs). To obtain your ECMECs certificate, please contact our customer support team, who will assist you in the process of claiming and receiving your credits. This ensures that you receive formal recognition of your learning and professional development through this course. Should you have any further inquiries regarding the credits or need additional support, our team is readily available to assist you.

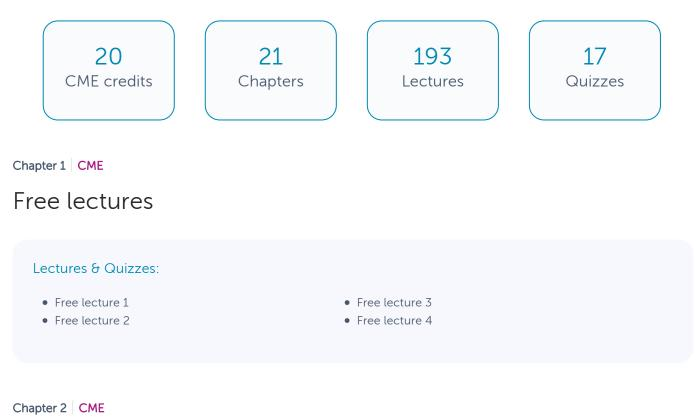

Introduction

In this chapter, we'll introduce the speakers and cover some foundational knowledge and jargon we'll use in this course.

- Welcome and introduction
- Introducing the speakers
- Ultrasound language
- SonoSkills Scanning Checklist: Operator
- SonoSkills Scanning Checklist: System
- SonoSkills Scanning Checklist: Transducer
- SonoSkills pathology checklist
- SonoSkills pathology checklist: case 1
- SonoSkills pathology checklist: case 2
- Starting off shoulder assessment
- Clinical shoulder tests
- MSK SJ Introduction

Biceps

In this chapter, we'll cover the (sono)anatomy, standardized protocol positions and some (sono)pathology cases of the long head of the biceps region.

Lectures & Quizzes:

- Long head of biceps anatomy
- Long head of biceps sonoanatomy
- Long head of the biceps tendon hands on SAX
- Long head of the biceps tendon hands on LAX
- Long head of the biceps tendon detailed hands on SAX
- Long head of the biceps tendon hands on measurements SAX
- Long head of the biceps tendon hands on stability testing SAX
- Long head of the biceps tendon part 1 sonopathology

- Long head of the biceps tendon part 2 sonopathology
- Biceps case #1 (54 yr old man, dislocated biceps)
- Biceps case #2 (56 yr old man with rupture of LHB)
- Biceps case #3 (58 yr old man loose body in biceps tendon sheath)
- Biceps case # 4 (64 year old man with biceps dislocation, tear of SSC and supra)
- Biceps case #5 (65 year old man with biceps luxation, SSC, Supra, Infra. Intact Teres Minor)
- MSK SJ Biceps

Chapter 4 CME

Pectoralis major

In this chapter, we'll cover the (sono)anatomy, standardized protocol positions and some (sono)pathology cases of the pectoralis major region.

Lectures & Quizzes:

- Pectoralis major anatomy
- Pectoralis major sonoanatomy
- Pectoralis major hands on LAX
- Pectoralis major hands on SAX

- Pectoralis major sonopathology
- Pectoralis major case #1 (64 yr old man ruptured deltoid)
- MSK SJ Pectoralis major

Chapter 5 CME

Rotator interval

In this chapter, we'll cover the (sono)anatomy, standardized protocol positions and (sono)pathology of the rotator interval region.

- Rotator interval anatomy
- Rotator interval sonoanatomy
- Rotator interval hands on SAX
- Rotator interval hands on LAX

- Rotator interval sonopathology
- Frozen shoulder sonopathology
- MSK SJ Rotator interval

Chapter 6 CME

Subscapularis

In this chapter, we'll cover the (sono)anatomy, standardized protocol positions and some (sono)pathology cases of the subscapularis region.

Lectures & Quizzes:

- Subscapularis anatomy
- Subscapularis sonoanatomy
- Subscapularis hands on LAX
- Subscapularis hands on SAX
- Subscapularis hands on detailed SAX
- Subscapularis vs coracoid process hands on LAX
- Subscapularis part 1 sonopathology
- Subscapularis part 2 sonopathology
- Subscapularis case #1 (49 yr old man Cacification SSC and Lavage)
- Subscapularis case #2 (43 yr old man subscap and biceps rupture)
- Subscapularis case # 3 (34 yr Man, fractured lesser tubercle)
- MSK SJ Subscapularis

Chapter 7 CME

Coracoid Process

In this chapter, we'll cover the (sono)anatomy, standardized protocol positions and some (sono)pathology cases of the coracoid process.

Lectures & Quizzes:

- Coracoid process anatomy
- Coracoid process sonoanatomy
- Coracoid process bone hands on LAX and SAX
- Coracobrachialis and short head of the biceps hands on SAX
- Coracobrachialis and short head of the biceps hands on LAX
- Pectoralis minor hands on SAX

- Pectoralis minor hands on LAX
- Coracoacromial ligament hands on LAX
- Coracohumeral ligament hands on LAX
- Coracoid process sonopathology
- Coracoid process case (58 year old man with fracture of the Coracoid Process)
- MSK SJ Coracoid Process

Chapter 8 CME

Ventral Shoulder - recorded Q&A Session

In this recorded Q&A session, course speaker Marc Schmitz covered all the questions you sent us before.

Lectures & Quizzes:

• Q&A - Ventral Shoulder

Chapter 9 CME

SASD bursa

In this chapter, we'll cover the (sono)anatomy, standardized protocol positions and some (sono)pathology cases of the SASD bursa.

Lectures & Quizzes:

- SASD bursa (sono)anatomy
- Pathology subacromial bursitis
- SASD bursa sonopathology

- SASD bursa case #1 (46 yr Man with fibrotic bursa etc.)
- SASD bursa case #2 (69 yr old man with degenerative shoulder (shiifting of bursal fluid)
- MSK SJ SASD bursa

Chapter 10 CME

SSP anatomy

In this chapter, we'll cover the (sono)anatomy of the supraspinatus.

Lectures & Quizzes:

- Supraspinatus tendon anatomy
- Supraspinatus rotator cable anatomy
- Supraspinatus muscle supraclavicular nerve anatomy
- Supraspinatus tendon part 1 sonoanatomy
- Supraspinatus tendon part 2 sonoanatomy
- Supraspinatus subacromial sonoanatomy
- Supraspinatus muscle suprascapular nerve sonoanatomy
- MSK SJ SSP anatomy

Chapter 11 CME

SSP Demo

In this chapter, we'll cover the standardized protocol positions of the supraspinatus.

- Supraspinatus tendon hands on SAX Modified Crass
- Supraspinatus tendon hands on SAX Crass
- Supraspinatus tendon hands on LAX Modified Crass
- Supraspinatus tendon hands on LAX Crass
- Supraspinatus tendon detailed 1 hands on SAX
- Supraspinatus tendon detailed 2 hands on LAX
- Supraspinatus versus infraspinatus tendon hands
- Supraspinatus tendon measurements hands on SAX + LAX
- Supraspinatus impingement hands on LAX
- Supraspinatus tendon 3x active abduction hands on LAX
- Acromiohumeral distance hands on LAX
- Supraspinatus muscle hands on SAX LAX
- MSK SJ SSP Demo

Chapter 12 CME

SSP pathology

In this chapter, we'll cover the (sono)pathology of the supraspinatus.

Lectures & Quizzes:

- Rotator cuff calcification sonopathology
- Rotator cuff calcification migration sonopathology
- Supraspinatus case #1 (37 yr Woman, Type 3 Calcification SS-tendon)
- Pathology tendon disorders rotator cuff
- Supraspinatus tendinopathy sonopathology
- Subacromial impingement sonopathology
- Clinical shoulder tests_subacromial impingement
- Supraspinatus tendon tears in general sonopathology
- Supraspinatus bursal sided partial tendon tears sonopathology
- Supraspinatus articular sided partial tendon tears sonopathology
- Supraspinatus mid tendon partial tendon tears sonopathology
- Supraspinatus full thickness tendon tears sonopathology
- Supraspinatus complete tendon tears sonopathology
- Massive rotator cuff tears sonopathology

- Supraspinatus muscle sonopathology
- Postoperative cuff sonopathology
- Supraspinatus case #2 (62yr Man supraspinatus tear, partial SSC)
- Supraspinatus case #3 (70 yr old man with Cuff tear not suitable for suture)
- Supraspinatus case #4 (74 yr old man with FTT of Supra)
- Supraspinatus case #5 (49 yr old man Partial Thickness Supraspinatus)
- Supraspinatus case #6 (82 yr man, dislocated biceps massive degenerative cuff tear)
- Supraspinatus case # 7 (77 year old man Massive Cuff Tear)
- Supraspinatus case #8 (82 year old woman with OA, cufftear and gigantic bursa)
- Supraspinatus case #9 (52 yr Woman, fractured GT)
- Supraspinatus case #10 (57 yr Man, fractured Greater Tubercle)
- Clinical shoulder tests Rotator cuff
- MSK SJ SSP pathology

Chapter 13 CME

AC / SC / Clavicula

In this chapter, we'll cover the (sono)anatomy, standardized protocol positions and some (sono)pathology cases of the AC / SC and Clavicula.

- AC / SC / Clavicula anatomy
- AC / SC / Clavicula sonoanatomy
- Acromioclavicular joint
- AC joint dynamical stress (horizontal adduction, horizontal adduction/resistance, cross arm manoevre, kettle bell) - LAX
- AC joint SAX
- Coracoclavicular ligaments (conoid and tapezied)

- Casus post traumatische synovitis
- AC joint case #1 (25 yr Man lateral clavicle osteolysis)
- AC joint measuring (width, height difference) LAX AC joint case #2 (29 yr old man with grade 5 ACjoint dislocation)
 - AC joint case #3 (57 yr old man with lipoma posterior to AC-joint)
 - AC joint case #4 (72 yr man Geyser Sign)
 - AC joint case #5 (70 yr old woman OA of the AC-

ligaments) - LAX

- SC joint (statically + dynamically) LAX
- Clavicula SAX
- AC sonopathology

joint)

- SC clavicula sonopathology
- Clinical shoulder tests: AC joint
- MSK SJ AC / SC / Clavicula

Chapter 14 CME

Infaspinatus/teres minor

In this chapter, we'll cover the (sono)anatomy, standardized protocol positions and some (sono)pathology cases of the infraspinatus / teres minor region.

Lectures & Quizzes:

- Infraspinatus / teres minor anatomy
- Infraspinatus / teres minor sonoanatomy
- Infraspinatus/Teres minor tendon hands on LAX
- Infraspinatus/Teres minor tendon hands on SAX
- Infraspinatus muscle hands on SAX + LAX
- Differentiating the infraspinatus and teres minor hands on SAX + LAX
- Teres minor hands on SAX
- Infraspinatus / teres minor sonopathology
- Infraspinatus muscle sonopathology
- Case infraspinatus
- MSK SJ Infaspinatus/teres minor

Chapter 15 CME

Axilla

In this chapter, we'll cover the (sono)anatomy, standardized protocol positions and some (sono)pathology cases of the axilla region.

Lectures & Quizzes:

- (Sono)anatomy of the axilla
- Axillary recess LAX
- Axillary recess SAX

- Lattisimus dorsi and subscapular muslces: axillary view SAX
- Sonopathology axilla
- MSK SJ Axilla

Chapter 16 CME

SASD Bursa & Supraspinatus / Superior, Dorsal and Inferior Shoulder - recorded Q&A Session

In this recorded Q&A session, course speaker Marc Schmitz covered all the questions you sent us before.

• Q&A - SASD Bursa & Supraspinatus / Superior, Dorsal and Inferior Shoulder

Chapter 17 CME

Glenohumeral joint

In this chapter, we'll cover the (sono)anatomy, standardized protocol positions and some (sono)pathology cases of the glenohumeral joint.

Lectures & Quizzes:

- Glenohumeral joint anatomy
- Glenohumeral joint sonoanatomy
- Anterior labrum (statically and dynamically) -Centralization humeral head anterior/posterior -LAX
- Dorsal Labrum and posterior recess (statically + dynamically), and centralization humeral head posterior/anterior LAX
- Inferior labrum (statically + dynamically) -Centralization humeral head inferior/posterior -LAX
- Pathology labrum
- Pathology GH osteoarthritis
- Glenohumeral joint sonopathology
- Glenohumeral joint case #1 (19 year old handball player with internal impingement)
- Glenohumeral joint case #2 (32 yr Man Anterior Labrum)
- Glenohumeral joint case #3 (45-year old woman with hypermobility but also OA)

- Glenohumeral joint case #4 (49 year old woman adhesive capsulitis)
- Glenohumeral joint case #5 (59 year old woman with posterior paralbral cyst)
- Glenohumeral joint case #6 (63 yr Man Paralabral cyst and aspiration)
- Glenohumeral joint case #7 (63 yr old man GH Osteoarthritis sent for surgery)
- Glenohumeral joint case #8 (64 yr old woman with OA and then Prosthesis)
- Glenohumeral joint case #9 (67 year old woman with _frozen shoulder_ that turned out to be OA)
- Clinical shoulder tests: Anterior instability
- Clinical shoulder tests: Gh osteoarthritis
- Clinical shoulder tests: Labral complex
- Clinical shoulder tests: Posterior tightness
- MSK SJ Glenohumeral joint

Chapter 18 CME

Nerves

In this chapter, we'll cover the (sono)anatomy, standardized protocol positions and (sono)pathology of the nerves in the shoulder.

- Brachial plexus anatomy
- Brachial plexus part 1 sonoanatomy
- Brachial plexus part 2 sonoanatomy
- Brachial plexus sonopathology
- Suprascapular nerve anatomy and sonoanatomy
- Suprascapular nerve in supraspinous notch
- Suprascapular nerve in spinoglenoid notch
- Axillary nerve and quadrilateral space anatomy and sonoanatomy
- Axillary nerve
- Nerves Sonopathology
- MSK SJ Nerves

Scapular

In this chapter, we'll cover the (sono)anatomy, standardized protocol positions and some (sono)pathology cases of the scapular region.

Lectures & Quizzes:

- Serratus anterior muscle (sono)anatomy
- Serratus anterior muscle demonstration
- Trapezius muscle (sono)anatomy
- Trapezius muscle demonstration
- Rhomboid muscle (sono)anatomy

- Rhomboid muscle demonstration
- Levator scapula (sono)anatomy
- Levator scapula demonstration
- Clinical shoulder tests: Scapula
- MSK SJ Scapular

Chapter 20 20 CME

Closing

In this chapter, we'll discuss how to put the learnings into practice and offer some next steps to advance your skills.

Lectures & Quizzes:

- Normal findings ultrasound
- Putting things together

- What's next?
- MSK SJ Final quiz
- Shoulder protocol positions: what, when, where?

Chapter 21 CME

Glenohumeral, Nerves, and Scapulothoracic Joint - recorded Q&A Session

In this recorded Q&A session, course speaker Marc Schmitz covered all the questions you sent us before.

Lectures & Quizzes:

• Q&A - Glenohumeral, Nerves, and Scapulothoracic Joint